Lazy 5 Ranch, 15100 Mooresville Road, Mooresville, N.C. February 20, 2014



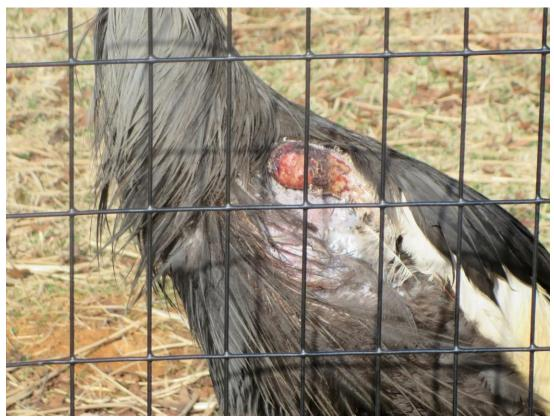

Photo 1 – A large, open, bloody wound on a crane's left wing



Photo 2 – A wound on a crane's left wing

Lazy 5 Ranch, 15100 Mooresville Road, Mooresville, N.C. February 20, 2014

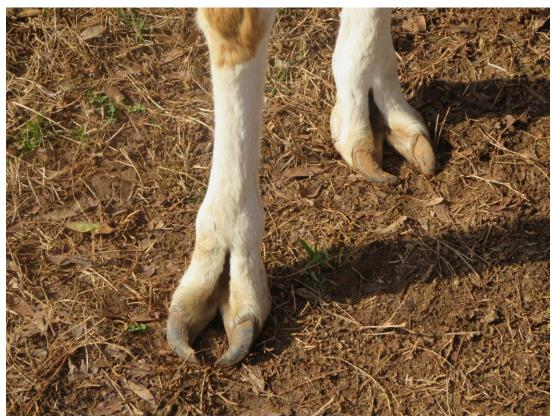

Photo 3 – A llama with overgrown hooves



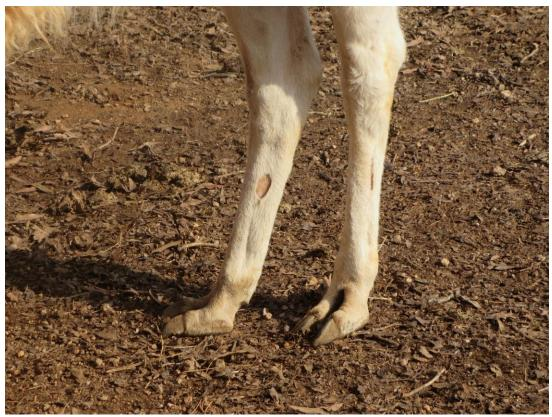

Photo 4 – A llama with a raw spot on his or her leg

Lazy 5 Ranch, 15100 Mooresville Road, Mooresville, N.C. February 20, 2014



Photo 5 – A matted llama



Photo 6 – A matted llama